

## The role of functional evaluation before anorectal surgery

#### Andrew P. Zbar MD FRCS (Ed) FRCS (Gen) FRACS FCCS

#### Introduction

The place of functional assessment of patients who are about to undergo anorectal surgery is controversial, but at the very manometric least. objective and/or assessment morphological sphincter provides a medicolegally useful baseline in procedures where there is a significant risk of sphincter injury. The opinions represented in this review are personal and experiential and reflect my own particular practice where approximately 20% of referred patients seen undergo reoperative reconstructive anal and/or perineal surgery. It is advisable that the colorectal trainee should familiarize himself with specialized physiological and imaging facilities available within his own institution and that he is able to grasp the rudimentary aspects of manometry and endosonography along with their Given the direction of interpretation. European and North American accreditation of consultant coloproctology, this would

represent a minimum examination requirement.

broad terms, functional evaluation In equates to a separable assessment, (where appropriate), of the physiology and pathophysiology encountered as well as the morphological determination in particular of sphincter integrity. These dual approaches are complementary and not competitive and although there is debate concerning their influence on surgical management and follow-up, (1) it is empirical that a more sophisticated assessment and understanding of patients where sphincter integrity is at risk has the potential of defining those likely to perform poorly even after standardized surgery and may, in the absence of a prospective evidence base, modify surgical actually alter or management.

#### Manometry Recommendations

In rudimentary terms, resting manometry defines internal anal sphincter (IAS) function with voluntary squeeze pressure reflective of external anal sphincter (EAS) power. These manometric values roughly correlate with disruptions in the IAS and/or EAS respectively and will be objective and reproducible values which may be of clinical and medicolegal significance in patients where the IAS is deliberately divided (open or closed IAS sphincterotomy or endoanal manipulation), where it is pharmacologically modified, or where it along with the EAS is transected (complex fistulectomy). Equally, there is justification in its use in patients where deliberate EAS sphincteroplasty is performed, as part of newer techniques designed to augment the IAS for principally passive incontinence, (such as autologous fat instillation, or prosthetic enhancement

procedures), or during the course of biofeedback therapies (2-5).

It is more likely that manometry will prove most useful in those patients presenting with some level of faecal incontinence. (or who are at risk of incontinence), rather than in those cases where the principal functional complaint is one of constipation or evacuatory difficulty (6). In the former setting, it is axiomatic that the clinical indications for preoperative manometry are contentious and there is currently little prospective evidence that it actually alters the surgical approach. In particular, our group has shown that there are fundamental differences between continent and incontinent outcomes in both resting and squeeze conventional manometry and vectorvolumetry in patients prospectively

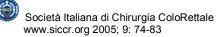

anal followed through internal sphincterotomy for topically-resistant chronic anal fissure (7,8) and that this appears to correlate with the preoperative finding of a reduced coronal length in some patients of the subcutaneous portion of the EAS which constitutively overlaps the IAS termination using endoanal magnetic resonance (MR) imaging (9,10). In these patients, there is then a predictability concerning poor functional outcome after IAS division where the distal anal canal will be left relatively unsupported. Even though poor functional outcome can be predicted in this group of patients by a combination of manometry and prior to deliberate IAS imaging sphincterotomy, it is impractical to test all patients and a clinical selection will usually take place on those individuals deemed at highest risk. In this respect, Pescatori and colleagues have also shown that the determination of those patients with preoperative hypertonia and chronic anal fissure. (perhaps only half the cases tested). will benefit clinically from a standard IAS sphincterotomy but that those who have either hypo- or normortonia preoperatively may benefit functionally from a more limited sphincterotomy procedure (11). There is currently, however, no prospective evidence that such an approach should convert some patients, (for example multiparous females or those with anterior anal fissures), from sphincterotomy to fissurectomy and advancement anoplasty, (12) but given the fact that standardized sphincterotomy may be more extensive than intended particularly in the comparatively short female anal canal, (13) it would seem wise that such surgery be tailored for different clinical scenarios which will be aided by preoperative manometric studies (14).

Similarly, there is little data to suggest that preoperative manometry influences the utilization of restorative rectal procedures (15) or may define patients better treated with a neorectal reservoir as opposed to a straight coloanal anastomosis, (16,17) although there may be some merit in its employment in patients undergoing such procedures who have a history of prior inflammatory bowel disease (IBD)-related anorectal sepsis or by virtue of age (18). Subtle parametric variations have been

described in an IAS-related function, the rectoanal inhibitory reflex (RAIR), in patients chronic constipation and faecal with (19,20) which appear to incontinence correlate with functional outcome ; most notably nocturnal urgency, following low resection anterior (21). Preoperative determination of poor rectoanal inhibition, (such as incomplete or delayed wave recovery), may define those patients at functional risk who undergo such surgical procedures where there is likely to be prolonged endoanal distraction and it remains to define whether such a parametric assessment of patients' manometric function will be predictive for the role of such a neorectal reservoir in patients undergoing low restorative proctectomy (22). Here, parametric differences in the nature of the RAIR wave in different anorectal disorders has at least suggested that the IAS, (as represented by the RAIR), be protected at all costs in restorative surgery and has explained some of the functional problems which have resulted following the newer techniques of haemorrhoidal surgery where the IAS has been inadvertently damaged since it is not separated from the haemorrhoidal complex. (23,24) Such procedures include stapled haemorrhoidopexy Ligasure and haemorrhoidectomy where а small percentage of patients with incontinence have been reported with attendant IAS damage. Further practical examples of this pre-procedural selective manometric approach may include use of the Altemeier's procedure in rectal prolapse where the author has found that an absent preoperative RAIR predicts for postoperative incontinence even after successful prolapsectomy (25).

It would also seem logical to selectively utilize manometry in some patients at risk of incontinence who are about to undergo repeat surgery for a complicated high transsphincteric or extrasphincteric fistula-in-ano, perhaps defining those cases who might benefit from a non-operative approach such as the instillation of fibrin glue (26) or from a more minimalist procedure such as longterm seton drainage. Here too, surgical decision making of modifications of prolonged seton therapy which deliberately

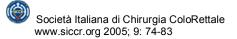

IAS employ preservation might be manometrically based, (27-29) with some early evidence to suggest that they preserve function without compromising fistula cure. The same selective approach to the use of manometry may be made in those patients undergoing sphincter repair for incontinence (30,31) or having some of the more complicated procedures such as artificial anal sphincter implantation, (33, 34) as well as in those who are undergoing total anorectal reconstruction, transendoscopic microsurgical removal of large, high tumours and as a simple objective non-invasive follow-up during trial sacral neuromodulation (35, 36). There is in all of these specialized cases where manometry is advised, no real evidence to favour the newer software vectorvolumetry over simple manometric measures, (like resting and maximal squeeze pressures), although there is a high correlation of the different parameters between the two techniques. (37,38) Equally, there is no strong evidence to utilize squeeze fatigue in routine assessment. The latter has been shown to be deranged in functional neurological disorders such as Parkinson's disease, (39) multiple sclerosis and in spinal cord injury (40) where manometric function may be useful to define

sphincter recovery in those patients who have been treated by defunctioning colostomy. This latter approach can also provide some objective data to assist in the timing of stoma closure in patients with extraperitoneal rectal trauma as well as in adult patients presenting with incontinence years after surgery for anorectal anomalies.

In the age of imaging, neurophysiologic testing has fallen away as part of routine coloproctologic practice. Pudendal nerve terminal motor latency (although easy to perform) has not had an established impact on clinical practice although its presence (particularly bilaterally) is associated with outcome after sphincteroplasty worse procedures (41). Needle electromyography (concentric or single fibre) has virtually disappeared from proctologic practice but simple contact EMG or plug electrodes may prove of use to define EAS activity in those who have been diverted for rectal trauma or severe sepsis where restoration of intestinal continuity is contemplated or in the decision making for anorectoplasty in imperforate anus (42). The surface and plug approaches are of course an integral non-invasive analysis of EAS function in the use of biofeedback therapies (43, 44).

### Imaging Recommendations

Because of the greater availability of imaging modalities such as endoluminal ultrasonography in many hospitals, imaging tests have become readily utilized although use should be selective and their complementary (45). The principal place of sphincter imaging has been in the field of faecal incontinence and in the preoperative delineation of the extent of perirectal sepsis in complex fistula-in-ano. Latterly, in complicated fistula, ultrasonography has been improved by real-time hydrogen peroxide use (46) or by ultrasonic enhancers well as by (47) as 3-dimensional reconstruction, (48) the software for which has been considerably advanced by incorporation of crystal movement within the probe housing. This has resulted in far less image degradation and in relative real time use for intraoperative display using the newer endoanal probes (49).

faecal incontinence, endoanal In sonography has delineated the presence of significant associated anomalies, such as deep-seated perirectal sepsis (50) and overly zealous sphincterotomies particularly where the anal canal is short (51) and it has eliminated the need for neurophysiologic sphincter mapping. The correlation between endosonographically defined EAS and IAS defects and surgical findings is proven (52) with recent 3-D reconstructed imaging suggesting that poor functional outcome may result from rostrally incomplete EAS repairs where the initial angle of the observable defect is directly proportional to its coronal length (53). Latterly, our group has been using intraoperative transperineal sonography in such cases to confirm that the rostral extent of the repair is adequate. In redo sphincteroplasties, the surgeon can decide with this preoperative information



how aggressively to mobilize the EAS without denervating or devascularizing it based on the preoperative images as well as when to add an anterior levatorplasty. Its use is also invaluable in those patients presenting with passive incontinence secondary to IAS injury where there is some preliminary evidence that IAS bulking agents like silicone (54), carbon beads, (55) collagen (56) or autologous fat (57) improve resting function.

In complex perianal fistula, the basic surgical requirements for adequate treatment include the definition of the site of an internal opening (or openings) and the relationship of the primary and secondary tracks to the main levator plate. The indications for imaging of fistula-in-ano are selective with only about 15% of cases requiring such specialized approaches (58). Important secondary effects of destructive perirectal sepsis include the delineation of IAS and/or EAS damage requiring definitive surgical repair or enhancement, obliteration of the perineal body needing secondary perineoplasty, the presence of an ano- or rectovaginal fistula, horseshoeing in the anteroanal or retrorectal spaces and definition of a primary pelvirectal origin of the sepsis (59). In the latter situation, if an ischiorectal abscess breaks through the levator plate with supralevator extension the treatment is drainage via the then whereas ischiorectal space. primary supralevator disease breaking through the pelvic floor and presenting in the ischiorectal fossa when drained will inevitably result in a high extrasphincteric fistula. Suspicion of such cases will require where available, surface MR imaging as an endorectal probe assembly (either ultrasound or MR) will couple poorly above the puborectalis and be unable to make this important distinction. This being said, I would recommend specialized imaging (depending on what is available in any given institution) when a fistula unexpectedly recurs, when there is suspicion that the fistula is high (i.e exceeds a third of the coronal length of the anal canal), when a rectovaginal fistula is suspected or where injudicious sphincter damage will result in impaired function by virtue of past history (e.g. multiparity, known pre-existent EAS damage or multiple

anorectal surgery). It is hard to be dogmatic here, but the most sensitive approach is probably by hydrogen peroxide-enhanced endoanal sonography (45) with recent evidence to suggest an advantage for 3-D reconstruction in the definition of the site of the internal

opening although this new modality provides comparatively poor delineation of secondary abscess collections and tracks (60). More recently, our group and others have shown that simple transcutaneous sonography has proven very useful in the separation of perineal from perianal sepsis, in the tracing of distant tracks and sinuses which exceed the focal distance of an endoluminal probe assembly, in the definition of anovaginal and anovestibular fistulae (61-63) and in the demarcation of intrarectal foreign bodies as a primary cause of sepsis. In our initial experience there is a high sensitivity for transperineal sonography in definition of the site of the internal opening and its anatomical relationship to the puborectalis but only moderate sensitivity and positive predictive value for ancillary abscesses gas (particularly if containing) and secondary tracks (unpublished results). These approaches then. (endoanal sonography, enhanced or reconstructed, transperineal ultrasound and surface MR imaging), will be complementary and not competitive with the coloproctologist referred complicated or recurrent cryptogenic and non-cryptogenic cases utilizing them in tandem to create an overall 3-dimensional blueprint of the anatomy of these tracks (and their secondary destructive effects which in their own right may require delayed reconstructive surgery) for optimal surgical outcome both in terms of fistula cure and functional continence preservation.

Recently, transperineal ultrasound has been used in dynamic real-time mode to assess those patients presenting with evacuatory difficulty in particular, but also with other functional disorders. This modality has been described for assessment of the anterior pelvic compartment in the diagnosis of stress urinary incontinence either by a transperineal (64) or a transintroital (65) approach. What is clear is that those patients who present with defaecation difficulty have a multiplicity of problems



which span across all 3 pelvic floor compartments in the main (66) and that in order to successfully eradicate the main symptomatology, multidisciplinary а with coloproctologists. approach gynaecologists, urologists and biofeedback technologists is required (67). Traditionally, defaecography, (or an extended defaecographic technique employing opacification of the small bowel, vagina, bladder, urethra and even the peritoneal cavity), has been used to dynamically assess evacuation using comparatively high dose radiation in the interpretation of cinedefaecation for the assessment of rectoceles, rectal prolapse, perineal descent and rectoanal intussusception (68). The technique is cumbersome. somewhat subjective and impractical in some young patients and has largely been replaced by dynamic MR imaging (69,70). Latterly, openarchitecture stand-alone MR units have been used to diagnose evacuation in a more physiological position particularly in the diagnosis of conditions like rectal prolaspe which only appear at the very end of defcaecation effort (71). Obviously, these open architecture MR imaging units are not widely available. More recently, our group (and others) have been successfully using hand-held transperineal probes in dynamic mode during forcible straining and contrast evacuatiuon sonography to assess the dynamic interplay between the pelvic floor compartments (72-74).

The technique is comparatively simple when compared with endoluminal sonography, although its interpretation is much more difficult requiring a substantial leaning curve. No specific preparation is required and it is wise if facilities exist to videotape the procedure for retrograde and orthograde scrolling. Dynamic transperineal ultrasonography (DTP-US) is performed using a curvilinear 7.5 or 10 MHz probe after liberal application of acoustic gel to the perineum and instilling 50 mL intravaginally as well as a similar amount into the rectum. For the diagnosis of both enterocele and peritoneocele, it is advisable that the patient ingest 100 mL of water soluble Gastrografin (Schering, ® UK) diluted 1:1 with tap water one hour prior to the examination. The examination of the anus is made with the transducer initially applied transversely to the perineal body with identification of the axial view of the anus using the landmark of the hypoechoic ring of the internal anal sphincter in an image which is similar to that obtained in the mid-anal canal using endoanal ultrasaonography. The transducer is then turned 180<sup>°</sup> to obtain a sagittal view of the contrast-filled rectum with extension of the hypoechoic internal anal sphincter appearing above and below the anal canal in profile. The anorectal junction is well seen with the bright hyperechoic elliptical bundle of the puborectalis sling demonstrable in relief. In the sagittal mode the examination should proceed to identify the brilliantly hyperechoic pubis and is then worked back by downward movement of the transducer against the perineum to locate the hypoechoic bladder and the urethrovesical junction; the position and movement of which will be dependent upon the filling status of the bladder at the time of the investigation (75).

The anal canal has already been identified in the initial ultrasound sweep for landmarks but is now examined in more detail during forcible straining and simulated evacuation of the intrarectal acoustic gel. Here definitive diagnoses may be made of rectocele, rectoanal intusussception (including its grade), perineal descent and rectal prolapse. The technique has provided a number of specific landmarks for the determination of the anorectal angle (ARA) as well as for specific movement during straining of the anorectal junction (ARJ) using the pubococcygeal line akin to that seen in conventional defaecography, where bony landmarks are more obvious with DTP-US since they can sometimes be obscured in proctography by film glare. Although it is recognized that these measurements have no clinical significance and are quite complex to perform with moderate interobserver variation, they do provide some validation of the DTP-US technique when compared with defaecography in presenting with patients evacuatory difficulty, where our group has shown a high correlation between ARA and ARJ values both at rest and during maximal straining using the two modalities in blinded fashion (76). In general, ARA during straining is



greater and ARJ is higher at rest with defaecography; a finding probably related to the inherent positional differences using the two techniques (77). The exact indications DTP-US (and its non-dynamic for counterpart) are still being configured, where comparative studies are required to ascertain its ability to match clinical grades of uterovaginal prolapse (78) as well as the standardization of its parameters after hysterectomy. This being said, it is an accurate modality in the delineation of rectocele and enterocele without attendant irradiation which mav be used intraoperatively the and in early postoperative phase (79).

In summary, the widespread availability of anoretal manometry and endosonography has resulted in a profusion of scientific papers concerning its use and interpretation in proctologic practice, however, there is little objective evidence that its unselected use alters clinical and operative management. In my practice manometry has a limited role as an objective marker of functional outcome following sphincteroplasty or in some selected cases of anorectal reconstruction. The hope for the future is that parametric assessment of IAS and EAS function will predict cases who

may benefit from the construction of neorectal reservoirs undergoing restorative proctectomy, that it will better establish the suitability for restoration of intestinal continuity after faecal diversion and that it will result in predictive indices for those undergoing IAS augmentation procedures or sacral neuromodulation. Imaging has an established place in the definition of EAS defects in faecal incontinence and currently defines the role of sphincteroplasty; an operation that may be in somewhat of a decline. Its use in complex perirectal sepsis is clear, but the astute colorectal surgeon understands limitations the of endosonography in high primary fistula-inano and in its destructive aftermath. In order to provide high quality coloproctological care in complex cases, a more sophisticated transperineal sonographic blend of techniques and surface MR imaging may be required. The place of DTP-US in the myriad of functional problems presenting to the coloproctologist or specialist pelvic floor clinic needs to be defined but it does appear to be accurate in the distinction of those patients with rectoceles who also have enteroceles and who are unlikely to benefit from simple endorectal or transvaginal repairs.

#### References

- Carty NJ, Moran B, Johnson CD: Anorectal physiology measurements are of no value in clinical practice. True or false? Ann R Coll Surg Engl 76: 276-80, 1994
- Shafik A: Perianal injection of autologous fat for treatment of sphincteric incontinence. Int Surg 78: 159-61, 1993
- Kenefick NJ, Vaizey CJ, Malouf AJ, North CS, Marshall M, Kamm MA: Injectable silicone biomaterial for faecal incontinenc due to internal anal sphincter dysfunction. Gut 51: 225-8, 2002
- 4. Davis K, Kumar D, Poloniecki J: Preliminary evaluation of an injectable anal sphincter bulking agent (Durasphere) in the management of

fecal incontinence. Aliment Pharmacol Ther 18: 237-43, 2003

- Vaizey CJ, Kamm MA: Injectable bulking agents for treating faecal incontinence. Br J Surg 92: 521-7, 2005
- Rao SS, Patel RS: How useful are manometric tests of anorectal function in the management of defecation disorders? Am J gastroenterol 92: 469-75, 1997
- Zbar AP, Aslam M, Allgar V: Faecal incontinence after internal sphincterotomy for anal fissure. Techniques in Coloproctology 4: 25-8, 2000
- Zbar AP, Beer-Gabel M, Chiappa AC, Aslam M: Fecal incontinence after minor anorectal surgery. Dis Colon Rectum 44: 1610-23, 2001



- Zbar AP, Kmiot WA, Aslam M, Williams A, Hider A, Audisio RA, Chiappa AC, deSouza NM: Use of vector volume manometry and endoanal magnetic resonance imaging in the adult female for assessment of anal sphincter dysfunction. Dis Colon Rectum 42: 928-33, 1999
- 10. Zbar AP, deSouza NM: The anal sphincter. In Endocavitary MRI of the pelvis. NM deSouza (ed) Harwood Academic Publishers, London 91-109, 2001
- 11. Pescatori M, Maria G, Anastasio G: "Spasm related" internal sphincterotomy in treatment of anal fissure. A randomized prospective study. Coloproctology 1:20-2, 1991
- 12. Zbar AP, Beer-Gabel M: Tailored sphincterotomy or fissurectomy and anoplasty? Dis Colon Rectum 45:1564, 2002
- Sultan AH, Kamm MA, Nicholls RJ, Bartram CI: Prospective study of the extent of internal anal sphincter division during lateral sphincterotomy. Dis Colon Rectum 37: 1031-3, 1994
- 14. Littlejohn DRG, Newstead GL: Tailored lateral sphincterotomy for anal fissure. Dis Colon Rectum 40: 1439-42, 1997
- 15. Belliveau P, Trudel J, Vasilevsky C, Stein B, Gordon PH : Ileoanal anastomosis with reservoirs: complications and long-term results. Can J Surg 42: 345-52, 1999
- 16. Ho YH, Tan M, Seow-Choen F: Prospective randomized controlled study of clinical function and anorectal physiology after low anterior resection: comparison of straight and colonic J pouch anastomosis pouch anastomosis. Br J Surg 83: 978-80, 1996
- Z'graggen K, Maurer CA, Mettler D, Stoupis C, Wildi S, Buchler MW: A novel colonic reservoir for rectal reconstruction: description of the technique. Gastroenterology 112: 1487, 1997 (A)
- Chapman JR, Larson DW, Wolff BG, Dozois EJ, Cima RR, Pemberton JH, Crownhart BS, Larson DR: Ileal pouchanal anastomosis: does age at the time of surgery affect outcome? Arch Surg 140:534-9, 2005

- Zbar AP, Aslam, M, Gold DM, Gatzen C, Gosling A, Kmiot WA: Parameters of the rectoanal inhibitory reflex in patients with idiopathic fecal incontinence and chronic constipation. Dis Colon Rectum 41: 200-8, 1998
- 20. Kaur G, Gardiner A, Duthie GS: Rectoanal reflex parameters in incontinence and constipation. Dis Colon Rectum 45: 928-33, 2002
- 21. Williamson MER, Lewis WG, Finan PJ, Millar AS, Holdsworth PJ, Johnston D: Recovery of physiologic and clinical function after low anterior resection of the rectum for carcinoma: myth or reality? Dis Colon Rectum 38:411-8, 1995
- 22. Zbar AP, Ramesh J: Parameters of the rectoanal inhibitory reflex in different anorectal disorders. Dis Colon Rectum 46: 557-8, 2003
- 23. Zbar AP, Takashima S, Hasegawa T, Kitabayashi K: Perineal rectosigmoidectomy (Altemeier's procedure): a review of the physiology, technique and outcome. Techniques in Coloproctology 6: 109-16, 2002
- 24. Hammond TM, Grahn MF, Lunniss PJ: Fibrin glue in the management of anal fistulae. Colorectal Dis 6:308-19, 2004
- 25. Zbar AP, Ramesh J, Salazar R, Pescatori M: Conventional cutting versus internal anal sphincter-preserving seton for high trans-sphincteric fistula: a prospective, randomized, manometric and clinical trial. Techniques in Coloporctology 7: 89-94, 2003
- 26. Athanasiadis S, Helmes C, Yazigi R, Kohler A: The direct closure of the internal fistula opening without advancement flap for transsphincteric fistulas-in-ano. Dis Colon Rectum 47: 1174-80, 2004
- 27. Zbar AP, Pescatori M: Internal anal sphincter preservation with seton rerouting in high transsphincteric anal fistula. Dis Colon Rectum 48:1666-8, 2005
- 28. Keating JP, Stewart PJ, Eyers AA, Warner D, Bokey EL: Are spcial investigations of value in the management of patients with fecal incontinence? Dis Colon Rectum 40: 896-901, 1997



- 29. Ternent CA, Shashidharan M, Blatchfrod GJ, Christensen MA, Thorson AG, Sentovich SM: Transanal ultrasound and anorectal physiology findings affecting continence and sphincteroplasty. Dis Colon Rectum 40: 462-7, 1997
- 30. Vaizey CJ, Kamm MA: Prospective assessment of the clinical value of anorectal investigations. Digestion 61: 207-14, 2000
- Liberman H, Faria J, Ternent CA, Blatchford GJ, Christensen MA, Thorson AG: A prospective evaluation of the value of anorectal physiology in the management of fecal incontinence. Dis Colon Rectum 44: 1567-74, 2001
- 32. Ha HT, Fleshman JW, Smith M, Read TE. Kodner IJ, Birnbaum EH: pressure Manometric squeeze difference parallels functional outcome after overlapping sphincter Dis Colon Rectum reconstruction. 44:655-60. 2001
- Madoff RD, Baeten CGMI, Christiansen J, Rosen HR, Williams NS, Heine JA, Lehur PA, Lowry AC, Lubowski DZ, Matzel KE, Nichols RJ, Secia M, Thorson AG, Wexner SD, Wong WD: Standards for anal sphincter replacement. Dis Colon Rectum 43: 135-41, 2000
- 34. Dodi G, Melega E, Masin A, Infantino A, Cavallari F, Lise M: Artificial bowel sphincter (ABS) for severe fecal incontinence: a clinical and manometric study. Colorectal Dis 2: 207-11, 2000
- 35. Vaizey CJ, Kamm MA, Turner IC, Nicholls RJ, Woloszko J: Effects of short-term sacral nerve stimulation on anal and rectal function in patients with anal incontinence. Gut 44: 407-12, 1999
- Matzel KE, Bittorf B, Stadelmaier U, Hohenberger W: Sacral nerve stimulation in the treatment of fecal incontinence. Chirurg 74: 26-32, 2003
- Yang Y-K, Wexner SD: Anal pressure vectography is of no apparent benefit for sphincter evaluation. Int J Colorect Dis 9:92-5, 1994
- 38. Zbar AP, Aslam M, Hider A, Toomey P, Kmiot WA: Comparison of vewctor volume manometry with conventional manometry in anorectal dysfunction.

Techniques in Coloproctol 2: 84-90, 1998

- Ashraf W, Pfeiffer RF, Park F, Lof J, Quigley EM : Constipation in Parkinson's disease: objective assessment and response to psyllium. Movement Disorders 12:946-51, 1997
- 40. Lynch AC, Anthony A, Dobbs BR, Frizelle FA: Anorectal physiology following spinal cord injury. Spinal Cord 38: 573-80, 2000
- 41. Hill J, Hosker G, Kiff ES: Pudendal nerve terminal motor latency measurements: what they do and do not tell us. Br J Surg 89: 1268-9, 2002
- 42. Kubota M, Suita S: Assessment of sphincter muscle function before and after posterior sagittal anorectoplasty using a magnetic spinal stimulation technique. J pediatr Surg 37: 617-22, 2002
- 43. Gaw J, Longo WE: Functional problems in the patient with a neurological disorder. In Complex Anorectal Disorders: Investigation and Management. SD Wexner, AP Zbar, M Pescatori (eds) Springer Verlag, London 725-46, 2005
- 44. Sultan AH, Kamm MA, Hudson CN, Nicholas JR, Bartram CI: Endosonography of the anal sphincters: normal anatomy and comparison with manometry. Clin Radiol 49: 368-74, 1994
- 45. Cheong DMO,Nogueras JJ, Wexner SD, Jagelman: DG (1993) Anal endosongraphy for recurrent anal fistulas: image enhancement with hydrogen peroxide. Dis Colon Rectum 36: 1158-60.
- 46. Chew SS, Yang JL, Newstead GL, Douglas PR: Anal fistula: Levovistenhanced endoanal ultrasound: a pilot study. Dis Colon Rectum 46:377-84, 2003
- 47. West RI, Zimmerman DDE, Dwarkasing F, Hop WCJ, Hussain SM, Schouten WR, Kuipers EJ, Felt-Bersma RJ :Prospective comparison of hydrogen peroxide-enhanced 3-D endoanal ultrasonography and endoanal MR imaging of perianal fistulas. Dis Colon Rectum 46: 1407-14, 2003
- 48. Williams AB, Bartram CI, Halligan S, Marshall MM, Nicholls RJ, Kmiot WA.

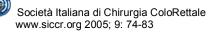

Multiplanar anal endosonography – normal canal anatomy:Colorectal Dis 3: 169-74, 2001

- 49. Abbasakoor F, Nelson M, Beynon J, Patel B, Carr ND: Anal endosonography in patients with anorectal symptoms after haemorrhoidectomy. Br J Surg 85: 1522-4, 1998
- 50. Sultan AH, Kamm MA, Nicholls RJ, Bartram CI: Prospective study of the extent of lateral anal sphincterotomy division during lateral sphincterotomy. Dis Colon Rectum 37: 1031-3, 1994
- 51. Tjandra JJ, Milsom JW, Schroeder T, Fazio VW : Endoluminal ultrasound is preferable to electromyography in mapping anal sphincteric defects. Dis Colon Rectum 36: 689-92, 1993
- 52. Sultan AH, Nicholls RJ, Kamm MA, Hudson CN, Beynon J, Bartram CI: Anal endosonography and correlation with in vitro and in vivo anatomy. Br J Surg 80:508-11, 1993
- Gold DM, Bartram CI, Halligan S, Humphries KN, Kamm MA, Kmiot WA:
  3-D endoanal sonography in assessing anal canal injury. Br J Surg 86: 365-70, 1999
- 54. Kenefick NJ, Vaizey CJ, Malouf AJ, North CS, Marshall M, Kamm MA: Injectable silicone biomaterial for faecal incontinenc due to internal anal sphincter dysfunction. Gut 51: 225-8, 2002
- 55. Efron JE, Corman ML, Fleshman J, Barnett J, Nagle D, Birnbaum E, Weiss EG, Nogueras JJ, Sligh S, Rabine J, Wexner SD: Safety and effectiveness of temperature-controlled radio-frequency energy delivery to the anal canal (Secca procedure) for the treatment of fecal incontinence. Dis Colon Rectum 46:1606-16, 2003
- 56. Kumar D, Benson MJ, Bland JE: Glutaraldehyde cross-linked collagen in the treatment of faecal incontinence. Br J Surg 85: 978-9, 1998
- 57. Shafik A: Perianal injection of autologous fat for treatment of sphincteric incontinence. Dis Colon Rectum 38: 583-7, 1995
- Sangwan YP, Rosen L, Riether RD, Stasik JJ, Sheets JA, Khubchandani IT: Is simple fistula-in-ano simple? Dis Colon Rectum 37: 885-9, 1994

- 59. ZbarAP,deSouza NM : Prospective comparison of endosonography, magnetic resonance imaging and surgical findings in anorectal fistula and abscess complicating Crohn's disease. Br J Surg 86:1093-4, 1999
- 60. Buchanan GN, Bartram CI, Williams AB, Halligan S, Cohen CR: Value of hydrogen peroxide enhancement of three-dimensional endoanal ultrasound in fistula-in-ano. Dis Colon Rectum 48: 141-7, 2005
- Bonatti H, Lugger P, Hechenleitner P, Oberwalder M, Kafka-Ritsch R, Conrad F, Aigner F, Mallouhi A, Bodner G (2003) Transperineale sonographie bei rektoanalen erkrankungen. Ultraschall in Med 24: 111-5.
- 62. Wedmeyer J, Kirchhoff T, Sellge G, Bachmann O, Lotz J, Galanski M, Manns MP, Gebel MJ, Bleck JS. Transcutaneous perianal sonography: a sensitive method for the detection of perianal inflammatory lesions in Crohn's disease. World J Gastroenterol 10: 2859-63, 2004
- Mallouhi A, Bonatti H, Peer S, Lugger P, Conrad F, Bodner G. Detection and characterization of perianal inflammatory disease. Accuracy of transperineal combined gray scale and color Doppler sonography. J Ultrasound Med 23: 19-27, 2004
- Schaer GN, Koechli OR, Scheussler B, Haller U. Perineal ultrasound for evaluating the bladder neck in urinary stress incontinence. Obstet Gynecol 85: 220-4, 1995
- 65. Koebl H, Bernaschek G, Dentinger J. Assessment of female urinary incontinence by introital sonography. J Clin Ultrasound 18: 370-4, 1990
- 66. Rotholtz NA, Efron JE, Weiss EG, Nogueras JJ, Wexner SD. Anal manometric predictors of significant rectocele in constipated patients. Techniques in Coloproctology 6: 73-7, 2002
- Davila GW, Ghoniem GM, Kapoor DS, Contreras-Ortiz O. Pelvic floor dysfunction management practice patterns: a survey of members of the international urogynecological association. Int Urogynecol J 13: 319-25, 2002



- Shorvon PJ, McHugh S, Diamant NE, Somers S, Stevenson GW. Defecography in normal volunteers: results and implications. Gut 30: 1737-49, 1989
- 69. Lienemann A, Anthuber C, Baron A, Kohz P, Reiser M. Dynamic MR colpocystorectography assessing pelvic floor descent. Eur Radiol 7: 1309-17, 1997
- Lienemann A, Sprenger D, Janssen U, Anthuber C, Reiser M. Functional MRI of the pelvic floor. Method and reference values. Radiologie 40: 458-64, 2000
- Schoeneneberger AW, Debatin JF, Guldenschuh I, Hany TF, Steiner P, Krestin GP. Dynamic MR defecography with a superconducting openconfiguration MR system. Radiology 206:641-6, 1998
- 72. Kleinübing H Jr., Jannini JF, Malafaia O, Brenner S, Pinho TM. Transperineal ultrasonography: new method to image the anorectal reguion. Dis Colon Rectum 43: 1572-4, 2000
- Piloni V. Dynamic imaging of the pelvic floor with transperineal sonography. Techniques in Coloproctology 5: 103-5, 2001
- 74. Beer-Gabel M, Teshler M, Barzilai N, Lurie Y, Malnick S, Bass D, Zbar A.

Dynamic transperineal ultrasound in the diagnosis of pelvic floor disorders: pilot study. Dis Colon Rectum 45: 239-48, 2002

- 75. Dietz HP, Clarke B. The influence of posture on perineal ultrasound imaging parameters. Int Urogynecol J Pelvic Floor Dysfunct 12:104-6, 2001
- 76. Beer-Gabel M, Teshler M, Schechtman E, Zbar AP. Dynamic transperineal ultrasound versus defecography in patients with evacuatory difficulty: a pilot study. Int J Colorect Dis 19: 60-7, 2004
- 77. Jorge JM, Ger GC, Gonzales I, Wexner SD. Patient position during cinedefecography: influence on perineal descent and other measurements. Dis Colon Rectum 37: 927-31, 1994
- Dietz HP, Broome J, Haylen BT. Ultrasound quantification of uterovaginal prolapse. Ultrasound Obstet Gynecol 18: 511-4, 2001
- 79. Dietz HP, Steensma AB. Posterior compartment prolapse on twodimensional and three-dimensional pelvic floor ultrasound: the distinction between true rectocele. perineal and hypermobility enterocele. Ultrasaound Obstet Gynecol 26:73-7, 2005